

**GORE® VIABAHN®**

Device Family

# JOIN THE NEXT GENERATION OF CARE

In the treatment of  
aortoiliac occlusive  
disease

*Together, improving life*



# The challenges of treating aortoiliac occlusive disease: An increasingly complex condition

≈10% U.S. adults (over 60 years old) affected by peripheral arterial disease (PAD)<sup>1,2</sup>

≈33% PAD cases involve the iliac arteries<sup>3</sup>

The incidence of aortoiliac occlusive disease is increasing,<sup>1</sup> leaving more patients vulnerable to a disease that, untreated, can cause:

- Pain
- Tissue loss
- Amputation

## Treatment guidelines

### TASC II A & B lesions:

Guidelines recommend an endovascular approach.<sup>4</sup>

### TASC II C & D lesions:

Guidelines recommend surgery, although multiple consensus and practice guidelines now generally endorse an endovascular-first strategy in experienced endovascular centers.<sup>4-7</sup>



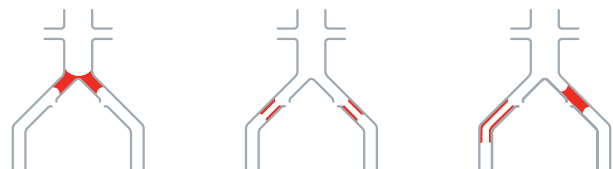

TASC II C Lesions



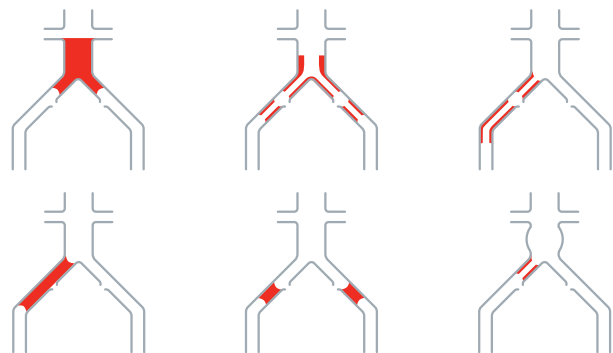

TASC II D Lesions



# Potential obstacles of endovascular treatment

## Challenges:

- Tortuous anatomies
- Severe stenosis
- Highly calcified occlusions

## Risks:

- Perforation or rupture of the iliac arteries and aortic bifurcation occurs in nearly 4% of cases and can be a life-threatening complication.<sup>8-11</sup>
- Rupture can be difficult to identify on the final angiogram, and may occur postoperatively, causing acute bleeding and hypotension.<sup>12,13</sup>









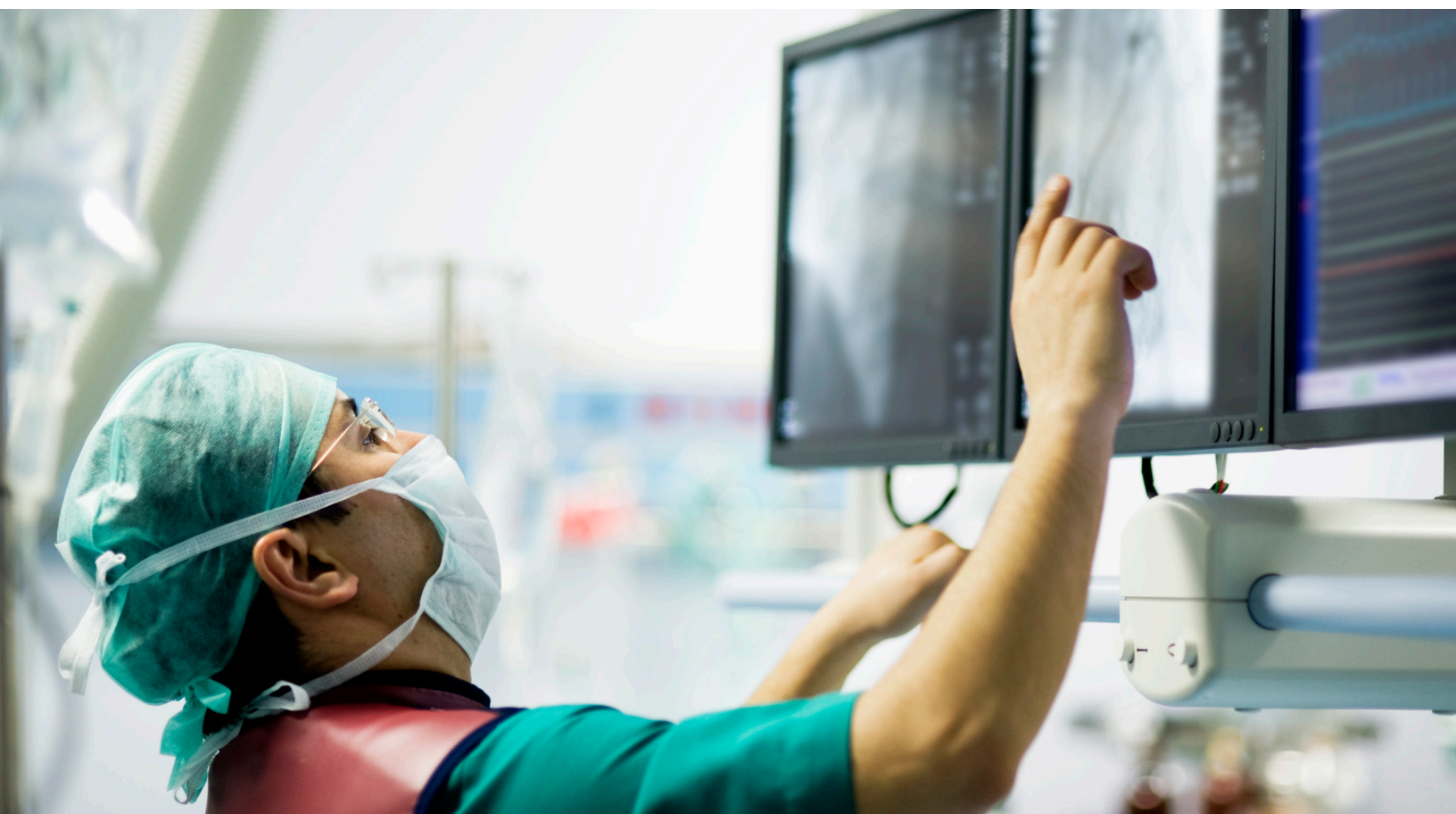

# Covered stents offer key advantages

Covered stents help address the shortcomings of bare metal stents<sup>10,14,15</sup> in treating complex aortoiliac occlusive disease:

- Exclude plaque.
- Prevent in-stent neointimal hyperplasia.<sup>14-16</sup>
- Decrease the risk of complications caused by distal embolization, perforation, rupture or dissection.<sup>11,17</sup>
- Cover and seal off vessel ruptures.
- Promote hemodynamic flow via a new flow lumen.

---

The Society for Vascular Surgery recommends covered stents in instances of severe calcification at risk of vessel rupture.<sup>17</sup>

---

Numerous studies with covered stents have shown excellent outcomes for treating complex aortoiliac occlusive disease



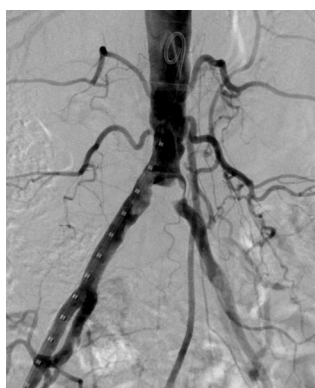

TASC II C & D lesions<sup>10,14</sup>



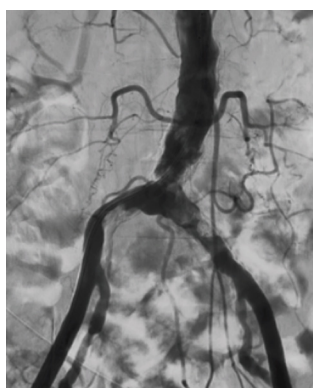

Aortic bifurcation lesions (kissing stent technique)<sup>11,16</sup>



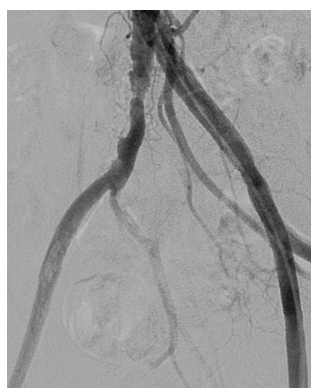

Highly calcified/difficult-to-dilate lesions<sup>10,11</sup>

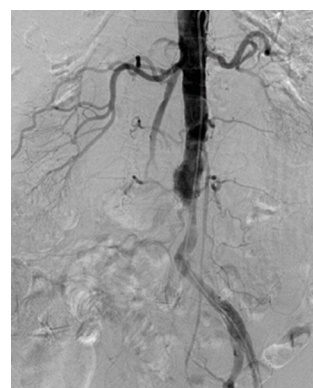

Total occlusions<sup>10,16,18</sup>



# Higher patency rates with covered stents

Comparative studies demonstrate a patency advantage of covered stents vs. bare metal<sup>10,14,15</sup>



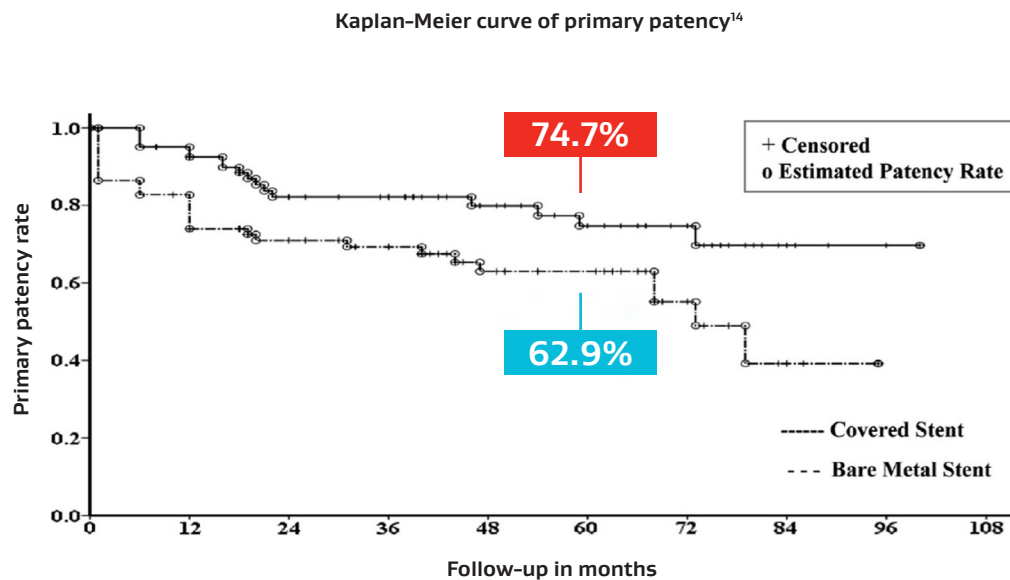

Kaplan-Meier curve of overall primary patency rates of both stent groups. The overall patency rate was 74.7% in the covered stent (CS) group vs. 62.9% in the bare metal stent (BMS) group at 60 months of follow-up (log-rank test,  $P = .01$ ). n at risk, number of stents at risk of severe restenosis.

“The 5-year results ... demonstrated that the covered stent has an enduring patency advantage over the bare metal stent in both the short and long terms ... and patients who received a covered stent required fewer revascularization procedures.”<sup>14</sup>

– Mwipatayi, et al.



## Covered stents have demonstrated:

Higher patency rates at the aortic bifurcation<sup>15</sup>

$P = .023$



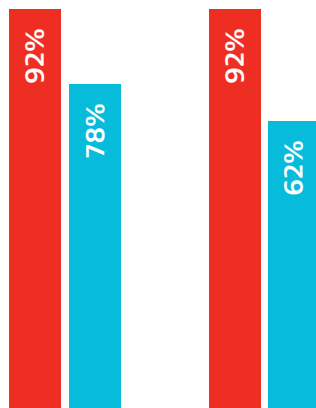

One-year

Two-year

Balloon expandable covered iliac kissing stents vs. bare metal stents at the aortic bifurcation

Higher midterm patency for TASC II D lesions<sup>10</sup>

$P = .03$



Three-year

Self-expanding covered stents vs. bare metal stents in iliac artery occlusions

■ Covered stents  
■ Bare metal stents

“In a subcategory of TASC II D, lesions with long-segment severe stenosis of both the common and external iliac arteries, covered stents should be considered as the primary line of treatment.”<sup>19</sup>

– Piazza, et al.

## Additional patient benefits vs. baseline

A systematic review and meta-analysis of 2 randomized controlled trials and 4 retrospective cohort studies (N = 744) compared outcomes with covered and uncovered stents when treating aortoiliac occlusive disease.<sup>20</sup>

The covered stent group demonstrated:



**+.08 higher ankle-brachial index (ABI)**  
(Mean difference: .08, 95% CI .07 to .09,  $P < .001$ )



**81% lower odds of reintervention**  
(Odds ratio: .19, 95% CI .09 to .42,  $P < .001$ )



# GORE® VIABAHN® DEVICE FAMILY

## VIABAHN® Device outcomes in iliac occlusive disease

Prospective, multicenter, single-arm study of 53 patients (61 limbs) with iliac artery occlusion or stenosis (mean lesion length: 6.9 cm; 48% of limbs in the external iliac artery)

91%

primary patency  
at 1 year<sup>21</sup>

95%

secondary patency  
at 1 year<sup>21</sup>



**The GORE® VIABAHN® Endoprosthesis  
with Heparin Bioactive Surface\***

\* As used by Gore, Heparin Bioactive Surface refers to Gore's proprietary CBAS® Heparin Surface.

**GORE® VIABAHN® VBX Balloon  
Expandable Endoprosthesis  
(VBX Stent Graft)**



**VBX Stent Graft outcomes in iliac occlusive disease**

Gore VBX FLEX Clinical Study: Prospective, multicenter, single-arm study of 134 patients with aortoiliac occlusive disease (32.1% TASC II C & D, 42.5% kissing stent)

**1-year outcomes**

**100%**  
technical success<sup>16</sup>

**94.5%**  
primary patency<sup>22</sup>

**99.5%**  
secondary patency<sup>22</sup>

**3-year outcomes**

**91.2%**  
freedom from target  
lesion revascularization  
(fTLR)<sup>22</sup>

**+.17**  
improvement in  
mean resting ABI  
( $P < .001$ ,  
.93 mean ABI)<sup>22</sup>

**92%**  
of patients improved  
≥ 1 Rutherford  
category versus  
baseline<sup>22</sup>

---

**The GORE® VIABAHN® Device family of covered stents  
offer the flexibility and conformability to safely and  
confidently address even the most complex cases.<sup>†,10,22</sup>**

---

<sup>†</sup> The GORE® VIABAHN® VBX Balloon Expandable Endoprosthesis indication includes de novo or restenotic lesions in iliac arteries, including those at the aortic bifurcation. The GORE® VIABAHN® Endoprosthesis indication includes lesions in the iliac arteries only. Product indications on last page.



# Clinically proven results

Physician-initiated **5-year** follow-up of patients from 3 centers participating in the VBX FLEX Study

5-year outcomes

89.5%

primary patency  
per lesion<sup>23</sup>

96.1%

primary assisted  
patency per lesion<sup>23</sup>

89.1%

fTLR per subject<sup>23</sup>



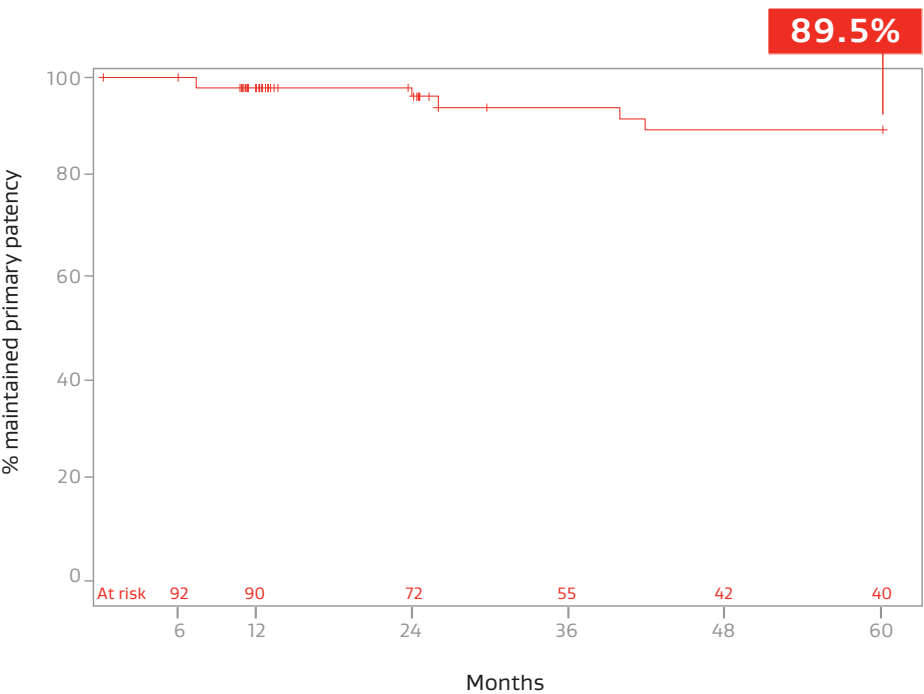

Kaplan-Meier graph of primary patency with number of lesions at risk

# Additional patient benefits vs. baseline

Follow-up of patients treated with the **VBX Stent Graft**

5-year outcomes

**+.15** improvement in mean  
resting ABI (from  
.82 to .95) [ $P < .001$ ]<sup>23</sup>

**3x** improvement in median  
WIQ measures<sup>23</sup>

**100%** of patients improved  
≥ 1 Rutherford  
category vs. baseline<sup>23</sup>





## Lesions for consideration:

# Aortoiliac bifurcation (kissing stent technique) lesions

### Common challenges

- Plaque shift
- Embolization concerns
- Flow dynamics
- Tapered anatomy
- Rupture risk

### The VBX Stent Graft delivers:

FTLR in kissing stents (N = 118)\*



FTLR at 5-year follow-up (N = 59)<sup>†,23</sup>



Before



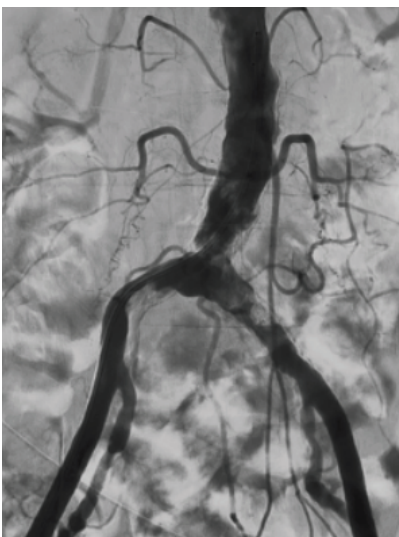

After



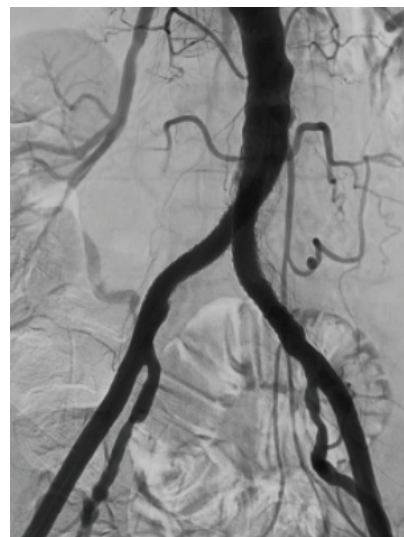

\* Data on file 2020; W. L. Gore & Associates, Inc; Flagstaff, AZ.

† 5-year follow-up subjects (N = 59) with 47.5% kissing stents.

# Moderate to severely calcified focal or diffuse lesions

## Common challenges

- Sufficient radial strength
- Embolization concerns
- Need for reintervention
- Rupture risk

## The VBX Stent Graft delivers:

FTLR in TASC II C & D lesions (N = 77)\*

1 year	97.4%
2 year	96.1%
3 year	94.5%

Before



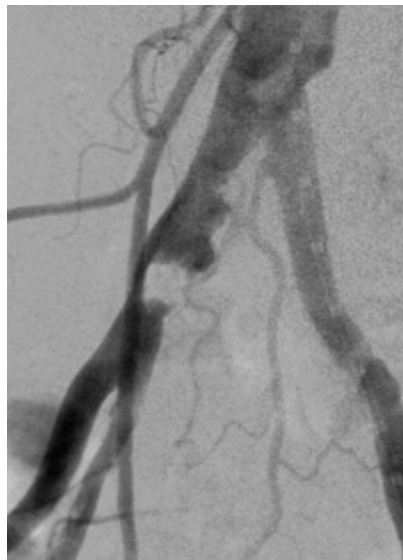

After





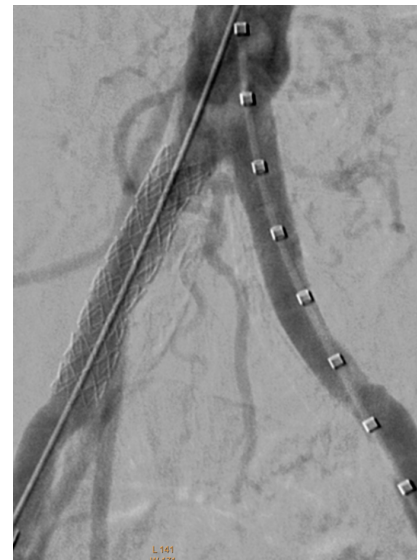

## Lesions for consideration:

# Focal or diffuse common iliac artery lesions

### Common challenges

- Embolization concerns
- Conformability
- Need for reintervention (e.g., neointimal hyperplasia)
- Rupture risk

### The VBX Stent Graft delivers:

- Independent stainless steel ring designed for flexibility and conformability.
- Highly flexible stent and catheter facilitate deployment.
- Graft covers and excludes disease (fluoropolymer including ePTFE).

Before



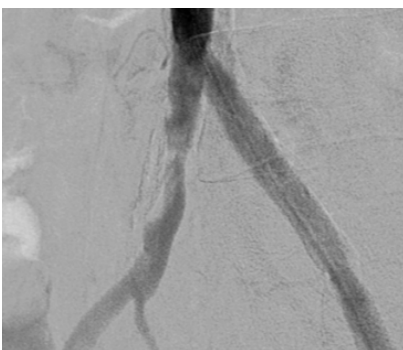

After



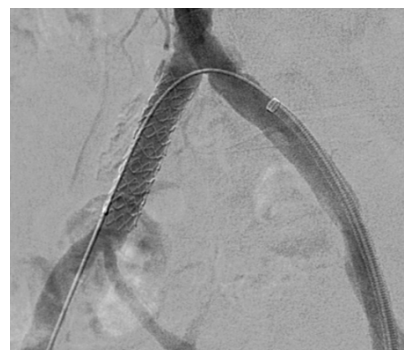

# Focal or diffuse external iliac artery lesions

## Common challenges

- Deployment accuracy
- Tortuosity
- Vessel movement
- Embolization concerns

## The VIABAHN® Device delivers:

- Single wire nitinol frame for flexibility, trackability and fracture resistance.
- CBAS® Heparin Surface for lasting thromboresistance.<sup>24</sup>
- ePTFE graft covers and excludes disease.

Before



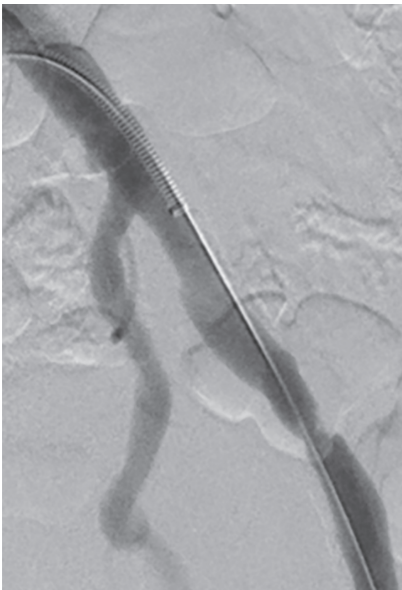

After





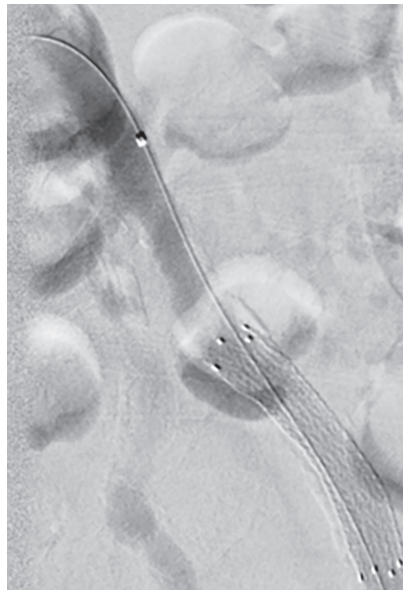

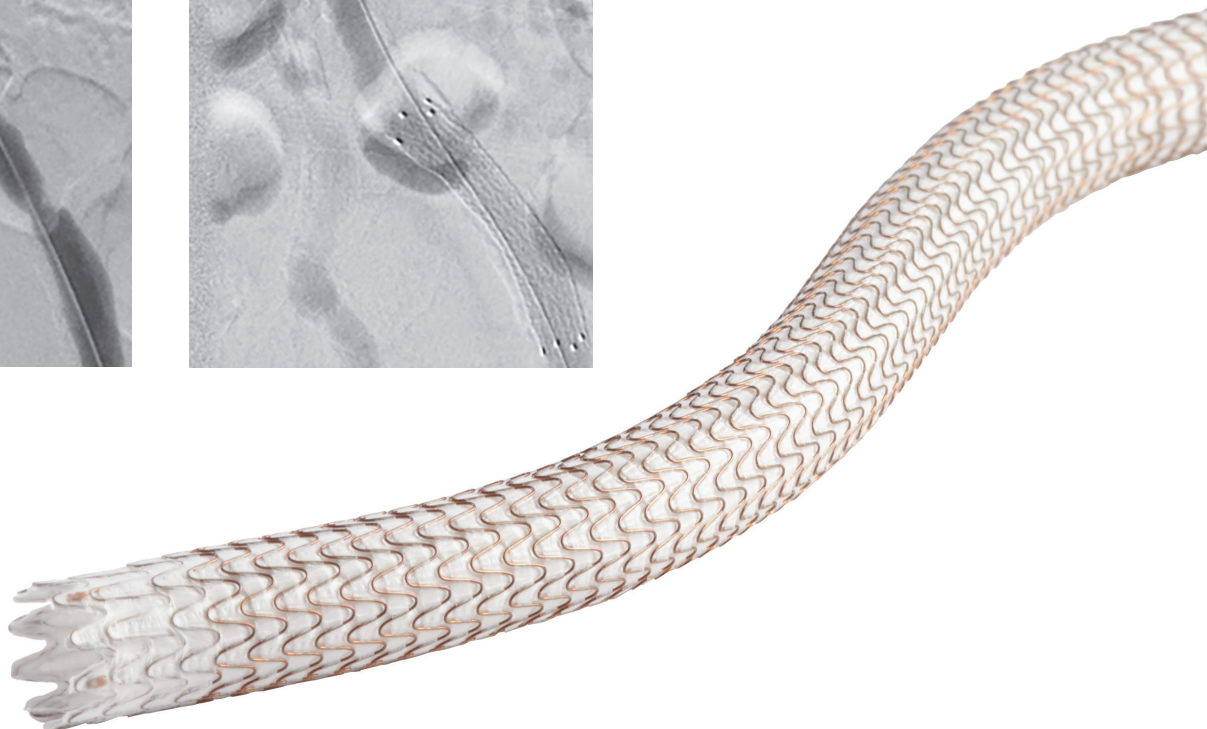

## REFERENCES:

1. Criqui MH, Aboyans V. Epidemiology of peripheral artery disease. *Circulation Research* 2015;116(9):1509-1526.
2. Cooke JP, Chen Z. A compendium on peripheral arterial disease. *Circulation Research* 2015;116(9):1505-1508.
3. Kumar V. Defining the role of covered stents in aorto-iliac interventions. *Interventional Cardiology* 2013;5(1):45-52.
4. Norgren L, Hiatt WR, Dormandy JA, Nehler MR, Harris KA, Fowkes FG; TASC II Working Group. Inter-Society consensus for the management of peripheral arterial disease (TASC II). *Journal of Vascular Surgery* 2007;45(1)Supplement 5:S5-S67.
5. Klein AJ, Feldman DN, Aronow HD, et al; Peripheral Vascular Disease Committee for the Society for Cardiovascular Angiography and Interventions. SCAI expert consensus statement for aorto-iliac arterial intervention appropriate use. *Catheterization & Cardiovascular Interventions* 2014;84(4):520-528.
6. Rossi M, Iezzi R. Cardiovascular and Interventional Radiological Society of Europe guidelines on endovascular treatment in aortoiliac arterial disease. *Cardiovascular & Interventional Radiology* 2014;37(1):13-25.
7. European Stroke Organisation, Tendera M, et al; ESC Committee for Practice Guidelines. ESC Guidelines on the diagnosis and treatment of peripheral artery diseases: document covering atherosclerotic disease of extracranial carotid and vertebral, mesenteric, renal, upper and lower extremity arteries: the Task Force on the Diagnosis and Treatment of Peripheral Artery Diseases of the European Society of Cardiology (ESC). *European Heart Journal* 2011;32(22):2851-2906.
8. Jongkind V, Akkersdijk GJ, Yeung KK, Wisselink W. A systematic review of endovascular treatment of extensive aortoiliac occlusive disease. *Journal of Vascular Surgery* 2010;52(5):1376-1383.
9. Indes JE, Pfaff MJ, Farrokhhyar F, et al. Clinical outcomes of 5358 patients undergoing direct open bypass or endovascular treatment for aortoiliac occlusive disease: a systematic review and meta-analysis. *Journal of Endovascular Therapy* 2013;20(4):443-455.
10. Piazza M, Squizzato F, Dall'Antonia A, et al. Outcomes of self expanding PTFE covered stent versus bare metal stent for chronic iliac artery occlusion in matched cohorts using propensity score modelling. *European Journal of Vascular & Endovascular Surgery* 2017;54(2):177-185.
11. Squizzato F, Piazza M, Pulli R, et al; ILIACS Registry Group. Covered versus bare metal kissing stents for reconstruction of the aortic bifurcation in the ILIACS registry. *Journal of Vascular Surgery*. In press.
12. Sobrinho G, Albino JP. Delayed rupture of the external iliac artery after balloon angioplasty and stent placement. *Journal of Vascular & Interventional Radiology* 2008;19(3):460-462.
13. Allaire E, Melliere D, Poussier B, Kobeiter H, Desgranges P, Becquemin JP. Iliac artery rupture during balloon dilatation: what treatment? *Annals of Vascular Surgery* 2003;17(3):306-314.
14. Mwapatayi BP, Sharma S, Daneshmand A, et al; COBEST co-investigators. Durability of the balloon-expandable covered versus bare-metal stents in the Covered versus Balloon Expandable Stent Trial (COBEST) for the treatment of aortoiliac occlusive disease. *Journal of Vascular Surgery* 2016;64(1):83-94.e1.
15. Sabri SS, Choudhri A, Orgera G, et al. Outcomes of covered kissing stent placement compared with bare metal stent placement in the treatment of atherosclerotic occlusive disease at the aortic bifurcation. *Journal of Vascular & Interventional Radiology* 2010;21(7):995-1003.
16. Bismuth J, Gray BH, Holden A, Metzger C, Panneton J; VBX FLEX Study Investigators. Pivotal study of a next-generation balloon-expandable stent-graft for treatment of iliac occlusive disease. *Journal of Endovascular Therapy* 2017;24(5):629-637.
17. Society for Vascular Surgery Lower Extremity Guidelines Writing Group, Conte MS, Pomposelli FB, et al. Society for Vascular Surgery practice guidelines for atherosclerotic occlusive disease of the lower extremities: management of asymptomatic disease and claudication. *Journal of Vascular Surgery* 2015;61(3) Supplement:25-415.
18. Laird JR, Zeller T, Holden A, et al; BOLSTER Investigators. Balloon-expandable vascular covered stent in the treatment of iliac artery occlusive disease: 9-month results from the BOLSTER Multicenter Study. *Journal of Vascular & Interventional Radiology* 2019;30(6):836-844.e1.
19. Piazza, Michele, et al; Outcomes of polytetrafluoroethylene-covered stent versus bare-metal stent in the primary treatment of severe iliac artery obstructive lesions. *Journal of Vascular Surgery* 2015; 62(5):1210-1218.
20. Hajibandeh S, Hajibandeh S, Antoniou SA, Torella F, Antoniou GA. Covered vs uncovered stents for aortoiliac and femoropopliteal arterial disease: a systematic review and meta-analysis. *Journal of Endovascular Therapy* 2016;23(3):442-452.
21. Lammer J, Dake MD, Bleyen J, et al. Peripheral arterial obstruction: prospective study of treatment with a transluminally placed self-expanding stent graft. *Radiology* 2000;217(1):95-104.
22. Panneton JM, Bismuth J, Gray BH, Holden A. Three-year follow-up of patients with iliac occlusive disease treated with the Viabahn Balloon-Expandable Endoprosthesis. *Journal of Endovascular Therapy* 2020;27(5):728-736.
23. Holden A, Takele E, Hill A, et al. Long-term follow-up of subjects with iliac occlusive disease treated with the Viabahn VBX Balloon-Expandable Endoprosthesis. *Journal of Endovascular Therapy*. In press.
24. CBAS® Heparin Surface. W. L. Gore & Associates, Inc. Accessed May 22, 2024. <https://www.goremedical.com/cbas/references>

**INDICATIONS FOR USE IN THE U.S.:** The GORE® VIABAHN® VBX Balloon Expandable Endoprosthesis is indicated for the treatment of de novo or restenotic lesions found in iliac arteries with reference vessel diameters ranging from 5 mm–13 mm and lesion lengths up to 110 mm, including lesions at the aortic bifurcation. The GORE® VIABAHN® VBX Balloon Expandable Endoprosthesis is also indicated for use with thoracoabdominal and pararenal branched devices indicated with the GORE® VIABAHN® VBX Balloon Expandable Endoprosthesis as a branch component. **CONTRAINDICATIONS:** Do not use the GORE® VIABAHN® VBX Balloon Expandable Endoprosthesis in patients with known hypersensitivity to heparin, including those patients who have had a previous incident of Heparin-Induced Thrombocytopenia (HIT) type II. Refer to *Instructions for Use* at [eifu.goremedical.com](http://eifu.goremedical.com) for a complete description of all applicable indications, warnings, precautions and contraindications for the market where this product is available.  $R_x$  Only

\* Not applicable to Reduced Profile GORE® VIABAHN® VBX Balloon Expandable Endoprosthesis. (BxB catalogue numbers.)

**INDICATIONS FOR USE IN THE U.S.:** The GORE® VIABAHN® Endoprosthesis with Heparin Bioactive Surface is indicated for improving blood flow in patients with symptomatic peripheral arterial disease in superficial femoral artery de novo and restenotic lesions up to 270 mm in length with reference vessel diameters ranging from 4.0 – 7.5 mm. The GORE® VIABAHN® Endoprosthesis with Heparin Bioactive Surface is indicated for improving blood flow in patients with symptomatic peripheral arterial disease in superficial femoral artery in-stent restenotic lesions up to 270 mm in length with reference vessel diameters ranging from 4.0 – 6.5 mm. The GORE® VIABAHN® Endoprosthesis with Heparin Bioactive Surface is indicated for improving blood flow in patients with symptomatic peripheral arterial disease in iliac artery lesions up to 80 mm in length with reference vessel diameters ranging from 4.0 – 12 mm. The GORE® VIABAHN® Endoprosthesis with Heparin Bioactive Surface is also indicated for the treatment of stenosis or thrombotic occlusion at the venous anastomosis of synthetic arteriovenous (AV) access grafts. **CONTRAINDICATIONS:** The GORE® VIABAHN® Endoprosthesis with Heparin Bioactive Surface is contraindicated for non-compliant lesions where full expansion of an angioplasty balloon catheter was not achieved during pre-dilatation, or where lesions cannot be dilated sufficiently to allow passage of the delivery system. Do not use the GORE® VIABAHN® Endoprosthesis with Heparin Bioactive Surface in patients with known hypersensitivity to heparin, including those patients who have had a previous incident of Heparin-Induced Thrombocytopenia (HIT) type II. Refer to *Instructions for Use* at [eifu.goremedical.com](http://eifu.goremedical.com) for a complete description of all applicable indications, warnings, precautions and contraindications for the markets where this product is available.  $R_x$  Only

 Consult Instructions  
for Use  
[eifu.goremedical.com](http://eifu.goremedical.com)

Products listed may not be available in all markets.

CBAS is a trademark of Carmeda AB, a wholly owned subsidiary of W. L. Gore & Associates, Inc.  
GORE, Together, improving life, VBX, VBX FLEX, VIABAHN and designs are trademarks of W. L. Gore & Associates.  
© 2022, 2024 W. L. Gore & Associates, Inc. 24PL1028-EN01 AUGUST 2024



<https://gmd.cm/ViabahnDeviceFamily>

W. L. Gore & Associates  
[goremedical.com](http://goremedical.com)

Asia Pacific +65 67332882 Australia/New Zealand 1800 680 424 Europe 00800 6334 4673  
United States Flagstaff, AZ 86004 800 437 8181 928 779 2771

